Egyptian Journal of Aquatic Biology & Fisheries Zoology Department, Faculty of Science, Ain Shams University, Cairo, Egypt. ISSN 1110 – 6131 Vol. 28(3): 403 – 413 (2024) www.ejabf.journals.ekb.eg



New Vision for Structure of Posterior Salivary Gland of *Octopus vulgaris* from the Red Sea, Egypt

Ali Ali Abd-Elrheem National Institute of Oceanography and Fisheries (N.I.O.F), Egypt

marinetoxins@yahoo.com

ARTICLE INFO Article History:

Received: Dec. 7, 2023 Accepted: Feb. 21, 2024 Online: May 29, 2024 <u>Keywords:</u> *Octopus vulgaris*, Posterior salivary gland, Nine cell type, Tetrodotoxin, Cell type, Connective tissue

The posterior salivary gland of Octopus vulgaris is apocrine and has a discrete character in the animal kingdom. In general, studying the evolution of any toxic organism typically starts with an examination of its defense system, including the minute structures with similar organisms across various phyla in the animal kingdom. The posterior salivary gland of Octopus vulgaris consists of a thick gland wall with a contraction function for pushing the toxin through the gland duct and into the pass tube, which opens in a buccal mass. The posterior salivary gland of Octopus vulgaris secretes toxic saliva, which is thermostable liquid resistant to heat and has a darkened blue appearance when stained with bromophenol blue, more pronounced than the venom. The present gland consists of nine types of cells associated with a canal that transports the toxin from the posterior to anterior salivary glands. These glands are located in the middle of the gland and consist of a mixture of circular and longitudinal muscle fibers, respectively. The secretion of the present gland is considered analogous to the evolutionary progression from octopus to the cobra snake. In the cobra snake, there are two types of cells with thick walls that aid in the contraction of the gland to push the toxin outside the mouth. In octopuses, two small cells represent an early evolutionary stage observed in glands across the animal kingdom, as recorded in the earliest records.

INTRODUCTION

Octopus vulgaris defense system is the first qualified and complete system in the animal's kingdom, appearing in the shape of cells and structure of glands which is never unclear for qualified researchers for toxicology. The best study for toxicology and evolution process in toxic animals starts with a study of the structure of the defense system through all toxic animals' phyla (Scheffer, 1991; Savitzky *et al.*, 2012; Brady *et al.*, 2017; Oziolor *et al.*, 2020; Cerda, 2023). The octopus is renowned for its comprehensive defense system, which includes remarkable swimming abilities. Despite lacking a traditional skeleton, its hydrostatic structure enables agile and fast movement, distinguishing it within the animal kingdom. Toxicologists try to find the relation between the defense system and the evolution process, as documented in the literature,

ABSTRACT

which may sometimes appear reversed. The recent literature indicates that toxicity in the same phylum has no different types or species between the same individual in the same phylum (Ueda et al., 2006; Kiriake et al., 2013; Kiriake et al., 2014; Saggiomo et al., 2021; Brighton Ndandala et al., 2023). The posterior salivary gland consists of a parenchymatic wall and muscle medulla, all composed of connective tissue to facilitate the contraction of gland secretion outside the gland. Moreover, there are nine types of cells, all of which secrete the toxin. Some types of cells are also used to store the toxic saliva, composed of tetradotoxin. The gland is composed of thick parenchyma and is similar to the anterior salivary gland, with small secretion granules scattered inside. This feature is common in Octopus vulagis (Martin, 1971; Matus, 1971; Barlow, 1972; Ebd Elrheem, 2022). The secretion of this gland and toxicity among toxic animals was defined about 125 years ago. However, there is a common misconception that only Hapalochlaena maculosa, a type of octopus, possesses toxicity. All feeding and environment are similar and the escaping of predators requires good adaptation, including shape, toxicity, inking, colorations, and finally coordination of the cartilaginous skeletal system with movement (Ebd Elrheem, 2022, **2023a**, **2023b**). The secretion of present gland is unique among animals, as it contains both anterior salivary glands that secret venom, while the posterior salivary gland secrets tetradotoxin in all members of the Octopoda class within the phylum Mollusca. The different types of secretion make animals more suitable for their environment. The fast acting secretion of the venomous anterior salivary gland is used for quickly incapacitating prey, while the secretion of the posterior gland provides protection against large predators. The cell types and shapes look resemble those found in toxic animals across the animal kingdom. This suggests a low level of differentiation, indicating a shared evolutionary process driven by adaptation to diverse environments. The secretions of the posterior salivary gland can immobilize prey for an extended period, providing protection against during feeding, the same secretions are used to quickly large-sized attackers. However, incapacitate prey (Matus, 1971; Martin et al, 1972; Oziolor et al., 2020). The amino acids composition inside the saliva indicate the presence of tetradotoxin in all types of octopuses, as revealed by sequence investigation, thus all previous secretions contain tetradotoxin. Staining with different types of stain types is very useful for the demonstration of all secretion types of these glands, and for understanding the natural structure of the cells. Younger octopuses exhibit lower toxicity (allometric toxicity) than adults, indicating a maturation process corresponding to secretion. This suggests that as animals progress in the feeding process, they become increasingly self-reliant and better suited to their environments (Gibbs et al, 1978; Raimundo et al., 2008; Moniz, 2022; Liu et al., 2023). This work aimed to demonstrate of secretion of this gland and provide evidence of its structure, particularly focusing on previously undescribed structure.

MATERIALS AND METHODS

Sampling

Samples of *Octopus vulgaris* were collected in March from one site on the Western coast of the Red Sea. This site is located 17km south of Safaga City (latitude 26° 38' N longitude 33° 59' E). The collection site is on rocky shores and samples were collected from the intertidal zone at the time of low tide. The collection was done by hand, and the samples were packed up. Each specimen was collected and put in plastic containers containing seawater. The specimens were

narcotized by adding menthol crystals (El-Naser Chemicals Company in Egypt) to the water surface of the jar and allowing them to relax. Specimens dissected in the field to get the studied organs were fixed and put in Bouin's solution for 24 hours for histological preparations.

Histological studies

Organs sectioned were cut off from the body and placed into Bouin's solution in seawater for 24 hours. Fixed parts were then passed to the graded series of alcohol from 30 to 100%. They were cleared in toluene three times each for 5 minutes then embedded in paraffin wax. Sectioning was made by microtome at 5- $7\mu m$ thickness. Moreover, sections were stained with the following stains:

- Harris hematoxylin and eosin combination (H&E) (Harris, 1900).
- Mercuric bromophenol blue for demonstration of general proteins (Mazia *et al.*, 1953). □ Periodic acid Sheaf's reaction (PAS) for the demonstration of polysaccharides in various cells and tissues (McManus, 1948).

The slides were dehydrated through an ascending series of ethanol after staining. They were then passed through xylene to mounting medium and covered with coverslips.

RESULTS

The shape of the *Octopus vulgaris* in the Red Sea is typical of the species and exhibits the same characteristics as the models shown in Fig. (1).

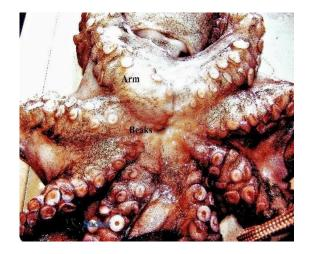

Fig. 1. The body plan of a marine Octopus vulgaris (Cuvier, 1797). (Ventral view)

Octopus vulgaris has a complete defense system including both the anterior salivary gland and posterior salivary gland. Both have a good contact point above the first stomach and below the buccal mass with direct contact by a pair of ducts connected the two glands. The gland consists of a wide, thick wall similar to previous animals and is composed of connective tissue parenchyma. It contains gland pressure cells (GPC), which are present in the beginning stages and are more



advanced compared to those found in cobra snakes. Also, type A (T.A) cells secrete the mucus (Mu) to facilitate the passing of toxic saliva through paired ducts of the glands. The gland is supplied with blood sinus to provide adequate blood flow, enabling gland enlargement (Fig. 2A, B, C, D, G, H, I, J). The second type of cells (T.B) are commonly observed as free-form cells and their function may involve supporting the parenchyma or having a free function (Fig. 2C). The fourth type of cells (T.C) exhibit a mixed shape, ranging from rounded to flattened, and serve multiple functions based on their structure as observed. The primary function is the secretion of the mucus (Mu), while the secondary function is the secretion of the saliva (Fig. 2D). The fifth type (T.E) exhibits a structure similar to the anterior salivary gland structure in Octopus vulgaris. These cells are commonly scattered throughout the gland parenchyma and secrete saliva. They are differentiated and stained by bromophenol blue stain (Fig 2D, I). The sixth type of cell T.F) appears as irregular in shape and performs mixed functions, including transporting saliva and secreting mucus (Mu) exclusively. These cells are stained by basic stains as H&E, but slightly. This indicates low acidophilic granules, as shown in Fig. (2E). The seventh type (T.G) appears completely rounded and is involved in transporting saliva to facilitate rapid defense. Similar to the previous type, it is lightly stained by basic stains (Fig. 2F). The eighth type (T.H) is also for transporting, but it is characterized by thick connective tissue within the cell. This type is commonly found in glands to supports the gland's transport function (Fig. 2G). The pair of ducts also make contact with both the anterior and posterior salivary glands, with the contact site referred to as the gland duct (GD) in this study. This duct is responsible for transporting the entire gland secretion from the posterior salivary gland to the anterior (Fig. 2H). The nine types of cells (T.I) are rounded and scattered with the parenchyma, but they are positioned deep. They secret saliva (S) and appear rounded and fanshaped. These cells are deeply stained blue at the sites of salvia secretion by basic stains such as H&E (Fig. 2H). Saliva cells (S) are visible in the section and are completely stained by basic stains (H&E) and bromophenol blue stain. Additionally, mucus secretion is observed in this gland, as shown in all previous figures (Figs. 2H, I, J).

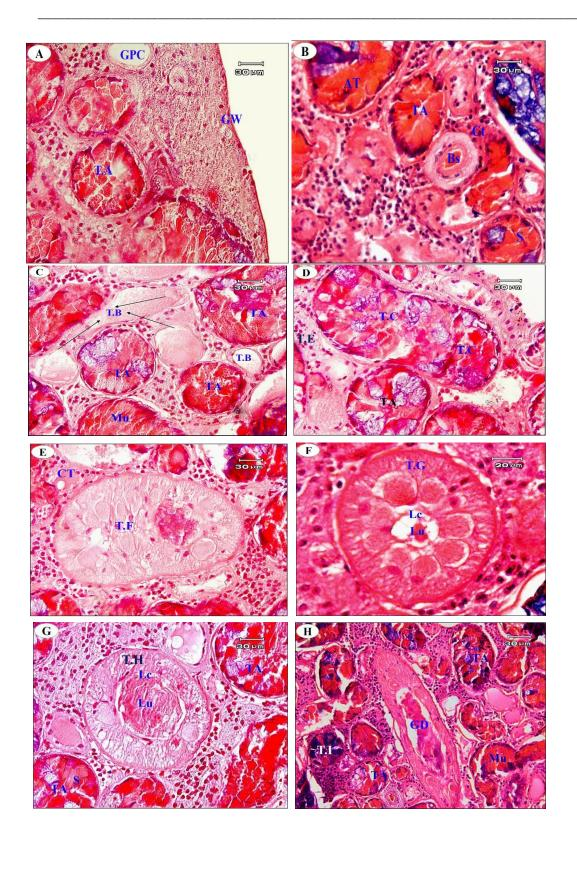



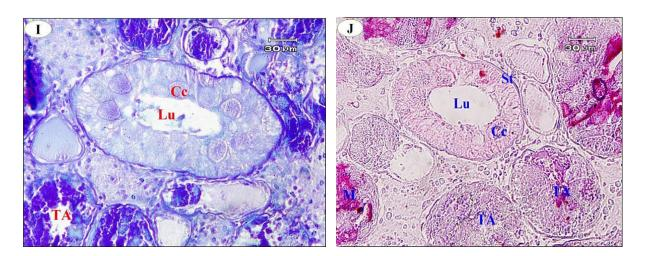

Fig. 2A- J. All images are taken at high magnification $(30-100\mu)$ and depict the structure of the posterior salivary gland of *Octopus vulgaris*. **A- H** stained with H&E show various types of cells including T.A, T.B, T.C, T.E, T.F, T.G, T.H, and T.I, as well as features such as Bs (blood sinus), GW (gland wall), C (connective tissue between cells), GB (gland parenchyma), GD (gland duct), and S (saliva). (I) stained by protein stain (Bromophenol blue stain) shows both types T.A and T.E, which secrete proteins. (J) stained by periodic acid chief (Carbohydrates stain) highlights mucus secretion sites in T.A cells

DISCUSSION

The posterior salivary gland of Octopus vulgaris exhibits a very advanced structure, which aids in reducing predation from larger prey animals. The structure of this gland is mentioned in those literatures, such as Matus (1971), Martin et al. (1972), Moustafa and Awaad (2016) and Elrheem (2022). The types of gland cells and the structure of their parenchyma are similar to the structure of the anterior salivary gland of Octopus vulgaris (Abd Elrheem, 2022). Pagella et al. (2014) discussed the structure and functions of different cells similar to those found in glands. The stain with bromophenol blue is positive in some cells, indicating their contents and structural nature. The mucus is positive for periodic acid stain, while the protein secretion gives a negative reaction by the same stain, in accordance with the basic science principle. The allometric phonemon is common in the animal kingdom for giving the relations between two changing parameters (Gibbs & Greenaway, 1978; Raimundo et al., 2008; Moniz, 2022; Liu et al., 2023). The development of animals in defense system is opposite to the development of animals during evolution, leading to a relationship that is commonly reversed (Ueda et al., 2006; Kiriake et al., 2013; Kiriake et al., 2014; Saggiomo et al., 2021; Brighton Ndandala et al., 2023). The evolution of the defense system through the animal kingdom is differentiated by position in the evolution site, thus the octopus occupies an advanced position in the systematic hierarchy by their defense system.

CONCLUSION

The aim of this study is to accurately describe the structure of the posterior salivary gland and to elucidate its features using various staining techniques, with the objective of identifying any differences between our findings and those of previous studies. This study elucidates the common cells that have not been previously described, providing evidence for all previously identified cells using various staining techniques.

REFERENCES

Abed Elrheem, **A. A.** (2022). The Anterior Salivary Gland of *Octopus vulgaris* Secret Protein and does not Secrete the Mucus, from the Red Sea, Egypt. *Egyptian Journal of Aquatic Biology and Fisheries*, 26(4):127-134. <u>https://doi.org/10.21608/ejabf.2022.248965.</u>

Abed Elrheem, **A. A. (2023)a**. How the Skin of *Octopus vulgaris* Makes the Animal Suitable for its Environment? *Egyptian Journal of Aquatic Biology and Fisheries*, 27 (1): 579-588. https://doi.org/10.21608/EJABF.2023.289218.

Abed Elrheem, **A. A**. **(2023)b.** How the Hyaline Cartilage is Formed in the Siphonopoda as the Model of Higher Organisms? *Egyptian Journal of Aquatic Biology and Fisheries*, 27 (4): 867-878. <u>https://doi.org/10.21608/EJABF.2023.313282.</u>

Allouche, J.; Rachmin, I.; Adhikari, K.; Pardo, L. M.; Lee, J. H.; McConnell, A. M.; Kato, S.; Fan, S.; Kawakami, A. and Suita, Y. (2021). NNT mediates redox-dependent pigmentation via a UVB-and MITF-independent mechanism. *Cell*, *184*(16):4268-4283. e4220.

Barnes, C. (2001). *Melanin: The Chemical Key to Black Greatness: The Harmful Effects of Toxic Drugs on Melanin Centers Within the Black Human* (Vol. 1). Lushena Books.

Benito-Martínez, S.; Salavessa, L.; Raposo, G.; Marks, M. S. and Delevoye, C. (2021). Melanin transfer and fate within keratinocytes in human skin pigmentation. *Integrative and Comparative Biology*, *61*(4): 1546-1555.

Brighton Ndandala, C.; Mustapha, U. F.; Wang, Y.; Assan, D.; Zhao, G.; Huang, C.; Mkuye, R.; Huang, H.; Li, G.; and Chen, H. (2023). The perspective of fish venom: An overview of the physiology, evolution, molecular and genetics. *Frontiers in Marine Science*, *10*, 1085669. Cerda, P. (2023). *Toxic Forms Most Beautiful: The Evolutionary Dynamics of Rear-Fanged Snake Venoms*

Chen, J.; Zhang, Y.; Wu, F.; Guan, B.; Du, X. and Wang, H. (2021). Cellulose nanofiber/melanin hybrid aerogel supported phase change materials with improved

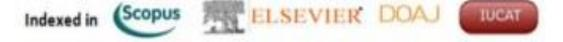

photothermal conversion efficiency and superior energy storage density. *Cellulose*, 28(15): 9739-9750.

Contreras-Moreno, F. J.; Muñoz-Dorado, J.; García-Tomsig, N. I.; Martínez-Navajas, G.; Pérez, J. and Moraleda-Muñoz, A. (2020). Copper and melanin play a role in Myxococcus xanthus predation on Sinorhizobium meliloti. *Frontiers in microbiology*, *11*: 94.

Frenzel, J. (1883). Ueber die sogenannten Kalkzellen der Gastropodenleber. Biol. Centralb. 3: 323-327.

Frenzel, J. (1885). Ueber die Mitteldaimdruse (Leber) der Mollusken. Arch. Mikr. Anat. 25: 48-84.

Frenzel, J. H. (1886). Mikrographie der Mitteldarmdrüse (Leber) der Mollusken. Erster Theil. Allgemeine Morphologie und Physiologie des Drüsenepithels. Nova Acta Ksl. Leop. Carol. Deutsch. Akad. Naturf. 48: 81–296.

Galvan, I. and Alonso-Alvarez, C. (2009). The expression of melanin-based plumage is separately modulated by exogenous oxidative stress and a melanocortin. *Proceedings of the Royal Society B: Biological Sciences*, 276(1670): 3089-3097.

Galván, I. and Jorge, A. (2015). Dispersive Raman spectroscopy allows the identification and quantification of melanin types. *Ecology and Evolution*, *5*(7): 1425-1431.

Galván, I. and Solano, F. (2015). Melanin chemistry and the ecology of stress. *Physiological and Biochemical Zoology*, 88(3): 352-355.

Gibbs, P. and Greenaway, P. (1978). Histological structure of the posterior salivary glands in the blue ringed octopus *Hapalochlaena maculosa* Hoyle. *Toxicon, 16*(1): 59-70.

Guindre-Parker, S. and Love, O. P. (2014). Revisiting the condition-dependence of melaninbased plumage. *Journal of Avian Biology*, 45(1): 29-33.

Harris, H. (1900).On the rapid conversion of haematoxylin into haematein in staining reactions. Journal of Applied Microscopic Laboratory Methods 3: 777–780.

Kiriake, A.; Suzuki, Y.; Nagashima, Y.; and Shiomi, K. (2013). Proteinaceous toxins from three species of scorpaeniform fish (lionfish Pterois lunulata, devil stinger Inimicus japonicus and waspfish Hypodytes rubripinnis): close similarity in properties and primary structures to stonefish toxins. *Toxicon, 70*: 184-193.

Kiriake, A.; Madokoro, M.; and Shiomi, K. (2014). Enzymatic properties and primary structures of hyaluronidases from two species of lionfish (Pterois antennata and Pterois volitans). *Fish physiology and biochemistry*, 40, 1043-1053

Lakhanova, K.; Kedelbaev, B.; Yeleugaliyeva, N.; and Korazbekova, K. (2022). Study of melanin distribution in the hair cells of Karakul lambs of different colours. *Small Ruminant Research*, *211*: 106693.

Liang, Y.; Han, Y.; Dan, J., Li, R.; Sun, H.; Wang, J., and Zhang, W. (2023). A highefficient and stable artificial superoxide dismutase based on functionalized melanin nanoparticles from cuttlefish ink for food preservation. *Food Research International*, *163*: 112211.

Liang, Y.; Zhao, Y.; Sun, H.; Dan, J.; Kang, Y.; Zhang, Q.; Su, Z.; Ni, Y.; Shi, S.; and Wang, J. (2023). Natural melanin nanoparticle-based photothermal film for edible antibacterial food packaging. *Food Chemistry*, 401: 134117.

Liu, H.; Zhang, X.; Liu, J.; and Qin, J. (2023). Vascularization of engineered organoids. *BMEMat*, e12031.

Mazaia, D.; Brewer. P.A and Alfert. M. (1953). The cytochemical staining and measurement of protein with mercuric bromphenol blue. The Biological Bulletin 104: 5767. Moreiras, H.; Seabra, M. C.; and Barral, D. C. (2021). Melanin transfer in the epidermis: The pursuit of skin pigmentation control mechanisms. *International journal of molecular sciences*, 22(9): 4466.

MacManus, J.F.A. (1948.). The histological and histochemical uses of periodic acid", *Stain Technol.*, 23: 99-108.

Martin, R. and Barlow, J. (1972). Localisation of monoamines in nerves of the posterior salivary gland and salivary centre in the brain of Octopus. *Zeitschrift für Zellforschung und Mikroskopische Anatomie*, 125(1): 16-30. <u>https://doi.org/10.1007/BF00306839</u>

Matus, A. I. (1971). Fine structure of the posterior salivary gland ofEledone cirrosa andOctopus vulgaris. *Zeitschrift für Zellforschung und Mikroskopische Anatomie*, *122*(1): 111-121. <u>https://doi.org/10.1007/BF00936120</u>

Mazia, D.; Philip A. B. and Max, A. (1953). 'The cytochemical staining and measurement of protein with mercuric bromophenol blue', The Biological Bulletin, 104: 57-67.

Moniz, H. A. (2022). *Phenotypic consequences of adaptive toxin production and resistance in coevolutionary partners* University of Nevada, Reno.

Moustafa, A. Y.; and Awaad, A. (2016). Comparative histopathological and histochemical impacts induced by the posterior salivary gland and ink sac extracts of *Octopus vulgaris* in mice. *The Journal of Basic & Applied Zoology*, 74: 23-36. https://doi.org/https://doi.org/10.1016/j.jobaz.2016.04.001

Netcharoensirisuk, P.; Abrahamian, C.; Tang, R.; Chen, C.-C.; Rosato, A. S.; Beyers, W.; Chao, Y.-K.; Filippini, A.; Di Pietro, S.; and Bartel, K. (2021). Flavonoids increase melanin production and reduce proliferation, migration and invasion of melanoma cells by blocking endolysosomal/melanosomal TPC2. *Scientific reports*, *11*(1): 1-14.



Oziolor, E. M.; DeSchamphelaere, K.; Lyon, D.; Nacci, D.; and Poynton, H. (2020). Evolutionary Toxicology-An Informational Tool for Chemical Regulation? *Environ Toxicol Chem, 39*(2): 257-268. <u>https://doi.org/10.1002/etc.4611</u>

Pagella, P.; Jiménez-Rojo, L.; and Mitsiadis, T. A. (2014). Roles of innervation in developing and regenerating orofacial tissues. *Cellular and molecular life sciences*, 71: 22412251.

Raimundo, J.; Vale, C.; Duarte, R.; and Moura, I. (2008). Sub-cellular partitioning of Zn, Cu, Cd and Pb in the digestive gland of native *Octopus vulgaris* exposed to different metal concentrations (Portugal). *Science of the total environment, 390*(2-3): 410-416.

Reis, H. C.; Turk, V.; Khoshelham, K.; and Kaya, S. (2022). InSiNet: a deep convolutional approach to skin cancer detection and segmentation. *Medical & Biological Engineering & Computing*, 1-20.

Saggiomo, S. L.; Firth, C.; Wilson, D. T.; Seymour, J.; Miles, J. J.; and Wong, Y. (2021). The geographic distribution, venom components, pathology and treatments of stonefish (Synanceia spp.) venom. *Marine Drugs*, *19*(6): 302.

Savitzky, A. H.; Mori, A.; Hutchinson, D. A.; Saporito, R. A.; Burghardt, G. M.;Lillywhite, H. B.; and Meinwald, J. (2012). Sequestered defensive toxins in tetrapod vertebrates: principles, patterns, and prospects for future studies. *Chemoecology*, 22: 141158.

Scheffer, R. (1991). Role of toxins in evolution and ecology of plant pathogenic fungi. *Experientia*, 47: 804-811.

Ueda, A.; Suzuki, M.; Honma, T.; Nagai, H.; Nagashima, Y.; and Shiomi, K. (2006). Purification, properties and cDNA cloning of neoverrucotoxin (neoVTX), a hemolytic lethal factor from the stonefish Synanceia verrucosa venom. *Biochimica et Biophysica Acta* (*BBA*)*General Subjects*, *1760*(11): 1713-1722.

Sinha, P.; Singh, M.; Sagar, T.; Jain, S.; and Bains, L. (2021). Cytological clues to Alternaria alternata. *Diagnostic Cytopathology*, *49*(7): E269-E272.

Steedman, H. (1950). Alcian blue 8GS: a new stain for mucin. Journal of Cell Science 3: 477-479Weinell, J. L.; Hooper, E.; Leviton, A. E.; and Brown, R. M. (2019). Illustrated key to the snakes of the Philippines. *Proceedings of the California Academy of Sciences*, 66(1): 1-49.

Yang, H. H.; Oh, K.-E.; Jo, Y. H.; Ahn, J. H.; Liu, Q.; Turk, A.; Jang, J. Y.; Hwang, B. Y.; Lee, K. Y.; and Lee, M. K. (2018). Characterization of tyrosinase inhibitory constituents

from the aerial parts of Humulus japonicus using LC-MS/MS coupled online assay. *Bioorganic* & *medicinal chemistry*, 26(2): 509-515.

Ye, Y.; Wang, C.; Zhang, X.; Hu, Q.; Zhang, Y.; Liu, Q.; Wen, D.; Milligan, J.; Bellotti, A.; and Huang, L. (2017). A melanin-mediated cancer immunotherapy patch. *Science immunology*, *2*(17): eaan5692.

